

Manuscript Number:

Title: Grey and white matter proportional relationships in the cerebellar vermis altered in schizophrenia

Article Type: Archival Report

Keywords: cerebellar vermis;
proportional relationships;
MRI;
volumetry;
morphometry;
schizophrenia

Corresponding Author: Mr Glenn Lawyer,

Corresponding Author's Institution: University of Oslo

First Author: Glenn Lawyer, Msc, BA

Order of Authors: Glenn Lawyer, Msc, BA; Ragnar Nesvåg, MD; Katarina Varnäs, Ph.D.; Gaku Okugawa, MD, Ph.D.; Ingrid Agartz, MD, Ph.D.

Abstract: Background: Magnetic Resonance Imaging studies frequently report abnormalities of the cerebellar vermis in schizophrenia, though with some discrepancies as to the nature and location of such abnormalities. Imaging studies typically investigate volumetric differences. Yet substantial evidence supports the hypothesis that scaling relationships control grey and white matter proportions in the mammalian brain. Assuming that proper scale relationships between tissue class volumes of the cerebellar vermis are necessary for healthy functioning, we examined proportional relationships between brain tissue class volumes in the vermis of healthy controls and patients with schizophrenia.

Methods: Measures of grey and white matter tissue volumes from three anatomical divisions of the vermis were obtained from 52 patients with chronic schizophrenia and 55 healthy controls. Cross-correlations of the tissue class volumes were computed for each subject group. The number of significant correlations in each

group were compared. In addition, the grey/white matter ratio was computed within and across each vermian division. Differences in mean and variance were assessed using t- and F-tests. A False Discovery Rate of 0.05 controlled for multiple comparisons.

Results: Among controls, thirteen of fifteen correlations were significant. Among patients, eight of fifteen correlations were significant. Five of the nine grey/white matter ratios had an increased mean in the patient group, and all of the variance were trend level or significantly increased in the patients.

Conclusions: These results show that tissue class volumes in the cerebellar vermis are strongly interrelated in controls, and that these relationships are disturbed in patients with schizophrenia.

Dear Editors,

Please find the manuscript “Grey and white matter scale relationships in the cerebellar vermis altered in schizophrenia” with this submission. The underlying conjecture of the paper is that relative volumes of different tissue types in a healthy brain are constrained by biological factors, and that disruption of these relationships is an important aspect of neuropathology. We focus our investigation on the cerebellar vermis, as growing evidence suggests that the cerebellum is involved in cognition and that vermis morphology is altered in schizophrenia. We believe that it is the first work to thoroughly investigate relationships between vermis tissue volumes in controls, and how these relationships might be altered in schizophrenia.

We tested the conjecture by cross-correlating grey and white tissue volumes in three regions of the vermis and by computing grey/white matter ratios in and between these regions, in healthy controls. The same analysis was performed on the patients. The measures appeared to be quite strong in the controls. Many were significantly altered in the patients. Inter-regional correlations (such as anterior superior grey matter to posterior superior grey matter) were most affected in the patients, while intra-regional correlations were much less affected. This allows speculation that overall loss of balance between tissue types is more disruptive than local reductions.

The current investigation was based on tissue volumes segmented into grey and white matter. A previous publication from our group¹ used the same volumes, unsegmented, to show that the patients had significantly reduced volumes compared to the controls. While the two studies are related, they differ in hypothesis, analysis, and discussion of the data.

Sincerely,

Glenn Lawyer*, Ragnar Nesvåg, Katarina Varnäs, and Ingrid Agartz.

* Corresponding author: Department of Psychiatry Pb. 85 Vinderen 0319 Oslo, Norway. Tel +352 661 967 244 Fax: +472 249 5861
email: D.G.Lawyer@medisin.uio.no

¹Okugawa G, Sedvall G, Agartz I. Smaller cerebellar vermis but not hemisphere volumes in patients with chronic schizophrenia. *American Journal of Psychiatry*. 2003;160:1614-1617. Included in submission.

Abstract: 243 words; Text: 3980 words; Figures: 1; Tables: 7; Supplementary
Material 0.

Grey and white matter proportional relationships in the cerebellar vermis altered in schizophrenia

Glenn Lawyer^{a,*} Ragnar Nesvåg^b Katarina Varnäs^{a,b}

Gaku Okugawa^c Ingrid Agartz^{a,b,d}

^a*Department of Psychiatry, University of Oslo, Oslo, Norway*

^b*Department of Psychiatric Research, Diakonhjemmet Hospital, Oslo, Norway*

^c*Department of Neuropsychiatry, Kansai Medical University, Osaka, Japan*

^d*Department of Clinical Neuroscience, Karolinska Hospital, Stockholm, Sweden*

Key words: cerebellar vermis, proportional relationships, MRI, volumetry,
morphometry, schizophrenia

* Corresponding author. Institute of Psychiatry, University of Oslo, P.O.
85, 0319 Oslo, Norway. Tel.: +47 2202 9968 Fax: +47 2249 5861 email:
d.g.lawyer@medisin.uio.no

Abstract

Background: Magnetic Resonance Imaging studies frequently report abnormalities of the cerebellar vermis in schizophrenia, though with some discrepancies as to the nature and location of such abnormalities. Imaging studies typically investigate volumetric differences. Yet substantial evidence supports the hypothesis that scaling relationships control grey and white matter proportions in the mammalian brain. Assuming that proper scale relationships between tissue class volumes of the cerebellar vermis are necessary for healthy functioning, we examined proportional relationships between brain tissue class volumes in the vermis of healthy controls and patients with schizophrenia.

Methods: Measures of grey and white matter tissue volumes from three anatomical divisions of the vermis were obtained from 52 patients with chronic schizophrenia and 55 healthy controls. Cross-correlations of the tissue class volumes were computed for each subject group. The number of significant correlations in each group were compared. In addition, the grey/white matter ratio was computed within and across each vermian division. Differences in mean and variance were assessed using t- and F-tests. A False Discovery Rate of 0.05 controlled for multiple comparisons.

Results: Among controls, thirteen of fifteen correlations were significant. Among patients, eight of fifteen correlations were significant. Five of the nine grey/white matter ratios had an increased mean in the patient group, and all of the variance were trend level or significantly increased in the patients.

Conclusions: These results show that tissue class volumes in the cerebellar vermis are strongly interrelated in controls, and that these relationships are disturbed in patients with schizophrenia.

1 Introduction

1 Morphological investigations of cerebellar volumetric abnormalities in schizophre-
2 nia patients primarily implicate the cerebellar vermis. A number of Magnetic
3 Resonance Imaging (MRI) studies have indicated vermal abnormalities in pa-
4 tients compared to controls, while reporting that differences in cerebellar hemi-
5 spheric volumes were non-significant (1; 2; 3; 4; 5; 6). Similar results have been
6 found by our group, in a study restricted to men (7) and in a study comparing
7 59 patients with schizophrenia to 57 matched controls (8).

8 Yet despite general agreement in these studies that disturbance of some type
9 exists, the nature of the disturbance is not consistent. Most of the just cited
10 studies found smaller vermis volumes in regions of the vermis (2; 3; 4; 5; 7; 8).
11 The studies differ, however, in which regions of the vermis show such difference.
12 Two studies (1; 6) which segmented the vermis into grey and white matter
13 both found increased white matter in the patients. Additional studies question
14 the existence of vermian reduction in schizophrenia (9; 10; 11).

15 Insight into both the nature and functional significance of vermian disruption
16 in schizophrenia may be gained by investigating proportional relationships
17 between grey and white matter tissue volumes. Brain developmental mecha-
18 nisms in healthy individuals of any mammalian species must strike a balance
19 between the strongly interacting factors of the number of neurons, the num-
20 ber and speed of inter-neuron connections, physical space restrictions, and
21 metabolic costs. These factors are hypothesized to dictate a species-specific
22 optimal isocortical architecture (12; 13). This optimal architecture would be
23 evidenced by proportional relationships between tissue types within individ-

24 uals of a given species, or as scaling laws relating tissue type volumes across
25 species. Indeed, such relationships are frequently observed. Strong correla-
26 tions between total brain volume and grey matter volume have been reported
27 in healthy human subjects (14), an effect which appeared to be independent
28 of gender. Many measures, including isocortical thickness (15), white matter
29 volume (15), and number of connections between cortical areas (16) follow ex-
30 ponential scaling laws as isocortical size increases across mammalian species.
31 The requirement for compact inter-neuronal wiring has been used to explain
32 cortical folding patterns in primates (17), and may also dictate the layout of
33 cortical areas (18).

34 The constraints which dictate proportional relationships in the isocortex also
35 apply in the cerebellum. In a simplified model where grey matter processes
36 information locally and white matter transmits both the inputs and outputs of
37 this processing, the theory predicts that grey matter and white matter volumes
38 in an anatomically distinct brain structure would have a proportional relation-
39 ship. The vermis can be subdivided along major fissures into three regions,
40 the anterior superior (lobules I–V), posterior superior (lobules VI–VII) and
41 posterior inferior (lobules VIII–X) (see Figure 1). This division has been used
42 in a number of studies of the vermis (1; 2; 4; 5; 8). The major fissures which
43 separate these divisions, along with the general lack of associative connections
44 in the cerebellum (19; 20), suggests that these divisions are anatomically dis-
45 tinct. The just postulated model predicts that grey and white matter tissue
46 volumes within each of these divisions would be strongly correlated in healthy
47 subjects. Correlations across regions would, under the model, suggest the pres-
48 ence of extra-vermian neuronal circuitry which required balanced input from
49 several vermian regions. The model further postulates that proper function

50 depends on a proper balance between tissue types. A smaller yet properly
51 proportioned vermis may not lead to noticeable functional impairment, while
52 a vermis with disturbed proportions, even if normal-sized, would, under the
53 model, would. This suggests that vermian disruptions in schizophrenia may
54 be characterized by alterations in correlations between tissue volumes.

55 The aim of this study was to examine proportional relationships in and be-
56 tween grey and white matter tissue volumes in the cerebellar vermis of healthy
57 individuals, and investigate if these relationships were altered in schizophrenia.
58 The guiding hypothesis was that cerebellar vermis tissue volumes in healthy
59 individuals are governed by strict scaling requirements, and that these pro-
60 portional relationships would be disturbed in schizophrenia.

61 **2 Materials and Methods**

62 *2.1 Subjects*

63 Subject recruitment and scan acquisition were conducted as part of the HU-
64 BIN project (21; 22) at Karolinska Institutet, Stockholm, Sweden. Subjects in
65 this study were unrelated Caucasian individuals living in Stockholm county in
66 Sweden. The patients were chronic, stable, medicated people recruited from
67 outpatient clinics in the Stockholm region. Control subjects were recruited
68 from a general population register and from hospital staff. Exclusion criteria
69 for all subjects included a current diagnosis for alcohol or drug usage disorder,
70 head trauma with loss of consciousness for more than 5 minutes, or severe
71 somatic disorder. Additional exclusion criteria for the controls were current
72 or past treatment for a psychiatric disorder or first degree relatives with a

73 psychotic disorder. All subjects completed a structured clinical interview by
74 a trained psychiatrist to confirm diagnosis or lack thereof. All subjects were
75 found to be healthy after physical exams and blood and urine tests. Recruit-
76 ment and diagnostic procedures used in the HUBIN project have been more
77 thoroughly described in (23; 24).

78 Data on the vermis was available on a large subset of the HUBIN material.
79 This included 55 healthy control subjects (37 men, 18 women) and 52 patients
80 (33 men, 19 women) with established schizophrenia (n=43) or schizoaffective
81 disorder (n=9) according to DSM-III and DSM-IV criteria. The mean age of
82 the patients was 42 ± 7.0 years, and mean duration of illness was 15.3 ± 7
83 years for men, 13.2 ± 7.8 years for women. The mean age of the controls was
84 37 ± 8.8 . A previous analysis of this subject material determined that there
85 was no significant difference in age between the patient and control groups,
86 both with and without respect for gender (8).

87 2.2 Scan acquisition and processing

88 Both T1- and T2-weighted Magnetic Resonance images (MRI) were acquired
89 from each subject, under the following parameters. T1: 1.5-mm coronal slices,
90 no gap, flip angle=35 degrees, TR=24 msec, TE=6.0 msec, number of ex-
91 citations=2, field of view=24 cm, acquisition matrix=256x192. T2: 2.0-mm
92 coronal slices, no gap, TR=6000 msec, TE=84 msec, number of excitations=2,
93 field of view=24 cm, acquisition matrix=256x192. Scans were acquired using a
94 1.5 Tesla GE Signa (GE, Milwaukee, Wis, USA) system at the Magnetic Res-
95 onance Research Center, Karolinska Hospital, Stockholm, Sweden, between
96 1999 and 2003. All scans were inspected by a neuroradiologist and found to

97 be free of pathological defects.

98 The MR images were processed using the BRAINS software (25; 26) following
99 published lab manuals. Each image was aligned to Talairach space. The tissue
100 class composition of each voxel was determined by multi-spectral discriminant
101 analysis (27). This process estimates the percentage of each tissue class type
102 in each voxel, which compensates for partial voluming effects. The tissue seg-
103 mentation was used to create a segmented image with the same alignment as
104 the T1 and T2 images.

105 Manual tracing, conducted using the aligned T1, T2, and segmented images,
106 was used to outline three regions of the cerebellar vermis: anterior superior
107 (AS, lobules I–V), posterior superior (PS, lobules VI–VII) and posterior infe-
108 rior (PI, lobules VIII–X). These are shown on a mid-sagittal image in Figure 1.
109 The tracing followed established anatomical landmarks (7; 8). The entire ver-
110 mis was traced, generally extending 5 slices on either side of the mid-sagittal
111 plane. The lateral boundaries were defined by the sagittal slice on which the
112 primary fissure and horizontal fissure disappeared from the image. Two indi-
113 viduals, both post-doctoral researchers with advanced degrees in psychiatry,
114 performed the tracing (IA and GO). Inter- and intra-rater reliabilities for the
115 volumetric measurements of non-segmented anterior vermis, posterior superior
116 vermis, and posterior inferior vermis were quite high, with the lowest intra
117 class correlation being 0.95 as measured using 10 randomly selected scans (8).
118 Grey and white matter tissue volumes were measured for each structure by
119 summing the percentage of the tissue in each voxel within each vermian region.

121 Cross-correlations of the grey and white matter tissue volumes of the three
122 vermian regions were computed separately for patients and controls. Cross-
123 correlating six measures (3 regions x 2 tissue types) resulted in fifteen infor-
124 mative correlations for each subject group. The significance of each of these
125 correlations was computed using Pearson's rho. Correlations significant in one
126 group but not the other were identified, and the total number of significant
127 correlations in each group was counted. Fisher's Z was used to test if the
128 individual correlations differed between groups.

129 To quantify the proportional relationships, grey to white matter tissue volume
130 ratios were computed for each subject. Ratios were computed both within and
131 across the subdivisions of the vermis. This resulted in three intra-region ratios
132 (grey/white matter in the AS, PS, and PI vermis) and six inter-region ratios
133 (AS grey/PS white matter; AS grey/PI white; PS grey/AS white; PS grey/PI
134 white; PI grey/AS white; PI grey/PS white). The mean and variance of these
135 ratios were computed separately for the patients and the controls. A two-tailed
136 heteroscedastic t-test was used to test for difference in means. An F-test was
137 used to test for difference in variances.

138 To test for more general scaling relationships, the ratio of each tissue type
139 to the total vermis volume was computed. The mean and variance of these
140 ratios were computed separately for the patients and the controls. A two-tailed
141 heteroscedastic t-test was used to test for difference in means. An F-test was
142 used to test for difference in variances.

143 The study's main hypothesis was that the controls would exhibit a strong cor-

relation structure, and that this structure would be disturbed in the patients. Evidence for or against this hypothesis was provided by the large number of supporting tests. As a small number of false positives in the supporting tests would not change inference regarding the main hypothesis, Benjamini's False Discovery Rate (FDR) (28) was used to determine a significance threshold properly compensating for the 60 comparisons (15 correlations in each of 2 groups + 15 Fisher's Z + 9 inter/intra-regional ratios + 6 total volume ratios). The FDR procedure is robust against positive dependencies between the tests (29), such as those in our analysis. Significance was defined as a false positive rate of 0.05, i.e. one in twenty of the reported positive test results can be expected to be false. Strong significance was defined as a false positive rate of 0.01.

The grey and white matter tissue volume measurements and their ratios were tested for normality using the Shapiro-Wilks test. Outliers, defined as samples more than 1.5 times the interquartile range above the third quartile or below the first quartile, were identified. The tests for normality and outliers were made separately on the patients and on the controls. The group comparisons of the correlations, the mean and variance of the ratios, and the tests for normality were repeated with outliers removed.

A preliminary analysis using Pearson's rho found that age and tissue volumes were significantly ($p < 0.01$) negative correlated in the controls, but not in the patients. Correlations between age and intra-regional tissue volume ratios were also significant in controls, but not in the patients. The measured correlation coefficients and p-values can be seen in Table 1.

It was decided not to control for age effects in the main study for several

169 reasons. Age effects were only present in the control subject group. Controlling
170 for age would lessen the variance in the controls, making any cross-correlations
171 in the tissue volumes of this group more significant. Not controlling for age
172 can thus be seen as a conservative approach. We also note that there were no
173 significant age differences between the two groups.

174 Additional preliminary analysis used Pearson's rho to test for correlations
175 between duration of illness and tissue volumes in the patients. No significant
176 correlations were found.

177 All statistical analysis was made using the R software package (30).

178 **3 Results**

179 The correlation structure was strong in the controls, and weakened in the
180 patients. Among controls, twelve of the fifteen measured correlations were
181 strongly significant in the FDR sense, and one additional correlation was sig-
182 nificant. The non-significant correlations were the PI grey to AS white matter
183 (p-value of 0.35) and PI grey to PS white matter (p-value of 0.03). Among
184 patients, eight of the correlations were strongly significant in the FDR sense.
185 These included all of the intra-regional grey to white matter correlations, all
186 of the inter-regional white to white matter correlations, the AS grey to PI
187 grey matter correlation, and the AS grey to PI white matter correlation. The
188 remaining correlations were not significant.

189 All correlations were positive with the exception of the non-significant PS grey
190 to PS white matter correlation in patients (corr. coef. -0.04). Tables 2 and 3
191 show the significance values for the controls and patients, respectively.

192 Fischer's Z tests indicated that three of the measured correlation coefficients
193 differed significantly between patients and controls. These were between the
194 PS grey and three other measures: AS grey (p-value of 0.002), AS white (p-
195 value of 0.006), and PI white (p-value of 0.003). Table 4 shows the results of
196 the Fisher's Z tests.

197 Significance was defined as uncorrected p-values at or below 0.017, which the
198 FDR procedure suggested would result in no more than 5% falsely positive
199 correlation tests. Strong significance was defined by the FDR procedure as
200 p-values at or below 0.005. While Bonferroni correction is probably too strict
201 given the dependencies between the measures, it is worth noting that eleven of
202 the correlations in the controls remained significant at an alpha of 0.01 after
203 Bonferroni correction for the 30 tests of correlation. Five of the correlations in
204 the patients remained significant at an alpha of 0.01 after Bonferroni correction
205 for 30 tests.

206 Patients had strongly significant higher mean grey/white matter ratios com-
207 pared to controls in the AS and PS vermis. Patient had strongly significant
208 higher inter-region mean AS/PS, PI/AS, and PI/PS grey/white matter ra-
209 tios. None of the other ratios had a significant difference in mean value. Pa-
210 tients had significant, and generally strongly significant, higher variance in
211 grey/white matter ratios for all measured ratios except the intra-region AS
212 and PS, which showed a trend towards significance (p-values of 0.03 and 0.02,
213 respectively), and the inter-region PI/AS grey/white matter ratio (p-value
214 0.07). Results for the ratios are given in Table 5

215 Patients had significantly different ratios of tissue volume to total vermis vol-
216 ume for all measures except PI white matter, which was identical in both

217 groups. The AS grey and PI grey matter, as a portion of the total vermis,
218 were increased in patients, while the proportions of AS white, PS grey, and
219 PS white matter were decreased. The only significant difference in variance in
220 these ratios was the PS grey, which had less variance in patients compared to
221 controls. The measures are shown in Table 6.

222 Outliers were found for the following measures. AS white matter had 1 patient
223 and one control outlier, PS grey had 3 patient outliers, PS white had 1 control
224 outlier, and PI white had 1 patient and 4 control outliers.

225 The Shapiro-Wilks test indicated that the assumption of normality was rea-
226 sonable for all of the patient measures, with the possible exception of the PS
227 grey (p-value of 0.049). When the three outliers were removed, the patient
228 PS grey appeared normal (p-value of 0.30). The assumption of normality was
229 reasonable for the controls, with the exception of the PI white matter (p-value
230 of 0.03). When the 4 outliers were removed, the Shapiro-Wilks test did not
231 quite reject the null hypothesis that the data represented a normal distribution
232 (p-value of 0.052).

233 Removing the outliers did not change which correlations were significant, nor
234 did it change which ratios had significantly different means. After removing
235 outliers, none of the differences in correlation coefficients were significant. Dif-
236 ferences in variance between patients and controls were no longer significant
237 for the PS/AS and PS/PI grey/white matter ratios. Difference in variance
238 became significant for the ratio of PI white matter to total vermis volume.
239 As removing outliers had minimal effect on the overall results, all tables and
240 results shown refer to the complete data, including the outliers.

241 4 Discussion

242 The main finding was that grey and white matter volumes within and across
243 vermal regions were strongly correlated in control subjects and markedly less
244 so in patients with schizophrenia. The finding of strong intra-region grey to
245 white matter correlations in the controls was consistent with a theory of bi-
246 ological constraints between grey and white matter volumes in anatomically
247 distinct brain structures. The strong inter-regional correlations, however, were
248 less strongly predicted as there is no direct neurological connectivity between
249 the different divisions of the vermis defined here (19; 20). This encourages
250 speculation that the inter-regional correlation in the controls could be modu-
251 lated by constraints involving the needs of a larger brain circuit. The present
252 results would not help settle the debate between those who hold that that
253 cerebellar function is limited to motor control and motor learning (31; 32; 20)
254 and those who find evidence suggesting that cerebellar structures play a role
255 in cognition and affect (33; 34; 35; 36).

256 The Fisher's Z tests showed that the direction of most of the correlations were
257 similar in both patients and controls. To the extent that the correlations reflect
258 biological constraints, this suggests that the same constraints were operating
259 in the patients as in the controls.

260 The weakening of correlational structure in the patients was limited to the
261 inter-regional correlations. None of the inter-region grey to white matter cor-
262 relations were significant, and only one of four inter-regions grey to grey mat-
263 ter correlations were significant. The three correlation coefficients which dif-
264 fered between the two groups were all inter-regional. All intra-region grey

265 to white matter correlations, however, were strongly significant. The lack of
266 inter-region grey matter correlations combined with the preservation of intra-
267 region correlations in the patients studied here allows for speculation that
268 loss of global coherence between vermal tissue volumes, rather than local-
269 ized smaller volumes, may contribute to the cognitive abnormalities charac-
270 teristic of the disease. The weakening of inter-regional correlations could be
271 interpreted to support the cerebellar-thalamic-cortical network hypothesized
272 in theories of cognitive dysmetria (37; 33). A relationship between cerebellar
273 dysfunction and both motor and cognitive deficit in schizophrenia also hints
274 at the existence of such connections (38).

275 While intra-region correlations were preserved in the patients, the intra-region
276 ratios were not. Patients had strongly significant higher grey/white matter
277 ratios in the AS and PS vermis, and a trend towards greater variance of this
278 ratio in all three regions of the vermis. This agrees with observations made
279 by (6).

280 Previous work has found disturbed proportional relationships in schizophre-
281 nia. One study observed an increase in the proportion of nitric oxide synthase
282 immunoreactive Purkinje cells in schizophrenia patients (39). Grey/white mat-
283 ter tissue volume proportions were altered in the striatum of patients with
284 schizophrenia, though the total volume of each structure showed no differ-
285 ence between patients and controls (40). A study of cortical volumes found
286 that patients with schizophrenia had weaker intra-frontal correlations (41) and
287 stronger positive and weaker negative fronto-temporal inter-correlations (42)
288 in comparison to healthy controls. Given that both the number of synapses per
289 neuron (15) and neuron density (43) normally scale with grey matter volume,
290 the observation of reduced neuropil in schizophrenia patients (44) can also be

291 considered disturbed scale.

292 The existence of vermian reductions in schizophrenia have been debated. A
293 study published in 2000 included an informal review of post-mortem, CT, and
294 MRI based investigations of vermian reductions in schizophrenia (11). The
295 authors reported inconsistency across studies, possibly due to technological
296 and methodological differences or small sample sizes in post-mortem studies.
297 The study included a post-mortem analysis of 12 patients and 12 controls, and
298 found no significant group differences in vermis volumes. It concluded that
299 the concept of cerebellar atrophy in schizophrenia patients was premature. A
300 contemporaneous post-mortem investigation of six subjects with a very bad
301 outcome and six healthy controls found no significant difference in vermis
302 volumes between the two groups (9).

303 More recent MRI studies, with presumably better image resolution than the
304 studies reviewed in (11), more consistently observed vermian abnormalities
305 in schizophrenia. A search of Pub Med performed in November 2007, using
306 the search terms “vermis” and “schizophrenia”, limited to studies published
307 after 1/1/1999, returned 42 results. Of these, ten contained comparisons of
308 vermis volumes between patients and controls, not counting the just discussed
309 review (11) and papers covered in that review. All ten were based on MRI
310 imaging. Four of these were from our group, and contained overlapping subject
311 samples. These studies consistently found volumetric reductions in patients
312 compared to controls (7; 8; 36; 45). Four additional, independent studies also
313 found reductions in patients compared to controls (2; 4; 3; 5). One study found
314 volumetric reductions only in patients co-morbid for alcohol abuse (10). Two
315 studies found increased vermian white matter volume in the patients (1; 6).
316 These studies are listed in Table 7.

317 The discrepancy between reductions observed when grey and white matter
318 were not differentiated (4; 3; 5; 8), and white matter increases when tissue
319 type was considered (1; 6) is difficult to explain. A post-hoc analysis of our
320 data found that the mean unnormalized white matter volumes were reduced
321 in patients. T-tests indicated that the differences were not likely to be due to
322 chance (uncorrected p-values: AS $p < 0.001$; PS $p < 0.001$; PI $p = 0.002$). No
323 difference in white matter between patients and controls was found in (10) ,
324 absent co-morbidity.

325 One possible explanation lies in differing definitions and measures of vermian
326 white matter. The previous studies measured white matter volume alternately
327 as a specific region (1) using 1.5 mm voxels, automated tissue segmentation
328 within manually traced regions using 1.5 mm voxels (10), or using voxel-based
329 Bayesian model with a post-processing resolution of 2 mm (6). The current
330 study used 1.5 mm voxels which could contain mixtures of tissue types. The
331 measures in the different studies may also vary due to differing scan/slice
332 alignment protocols. Different normalization routines would also affect the
333 measures. Observed white matter differences in (6) became more significant
334 when volumes were normalized to cerebellar volume.

335 Age and illness duration effects could also play a role. Significant correlations
336 between age and white matter volumes were observed in our healthy con-
337 trol subjects, but not patients. Results for control subjects were not reported
338 in (6), but it was noted that correlations between age and white matter vol-
339 ume were non-significant in patients. Whole-brain grey/white matter tissue
340 volume ratios are age varying (46; 47), declining linearly from 1.3 at age 20
341 to 1 at age 50, and then jumping to 1.5 at age 100. The mean subject age in
342 our data was just under 40 years (patients and controls combined), while it

343 was just under 32 years in (6). Subjects in (1), however, had mean age of just
344 under 38 years, and in (10) 45.5 years.

345 We did not observe any correlations between tissue volumes and duration
346 of illness, while (6) reported a significant positive correlation between white
347 matter volume and duration. It has been observed that correlation between
348 duration and Purkinje cell size trend towards significance (48).

349 It has been suggested that schizophrenia may make patients more susceptible
350 to alcohol-related volumetric loss in the vermis (10). Effort has been made
351 to control for possible confounding effects of alcohol in the subjects studied
352 here. The patients were all under long-term care, and none had a current
353 alcohol abuse or dependence diagnosis (8). A follow-up study of alcohol usage
354 in a subset of the subjects used showed that alcohol usages was unlikely to
355 be a confounding factor (45). In reference to the just discussed discrepancies
356 between our findings and those of (6), that study also excluded subjects with
357 a current diagnosis of alcohol or drug dependence. Alcohol was not mentioned
358 in (1).

359 One significant limitation of this study lies in the accuracy of the tissue seg-
360 mentation. The vermis has a highly convoluted nature. This is likely to produce
361 partial voluming effects which the image processing software cannot perfectly
362 resolve. While the measures used have been fully validated in cortical areas,
363 their reliability in the cerebellum is not beyond question. It was somewhat
364 comforting to observe the age/tissue volume correlations in the healthy con-
365 trols.

366 5 Conclusion

367 The balance between grey matter and white matter tissue volumes within and
368 between vermian regions were observed to be very strong in healthy controls
369 but disrupted in schizophrenia.

370 Acknowledgments

371 This study was financially supported by the Wallenberg Foundation and the
372 Norwegian Research Council (160181/V50). The work was done at the Uni-
373 versity of Oslo. None of the funding organizations took part in collection,
374 management, analysis or interpretation of the data. Dr. Erik Jönsson per-
375 formed the detailed diagnostic interviews. Monica Hellberg, Emma Bonnet
376 and Lilian Frygnell have assisted in recruitment and handling of patients at
377 the Karolinska Hospital throughout the study period. Dr. Gaku Okugawa and
378 Dr. Chiharu Tamagaki performed the manual tracings and measurements of
379 the vermis.

380 Financial Disclosures

None

References

- [1] Levitt, J., McCarley, R., Nestor, P., Petrescu, C., Donnino, R., Hirayasu, Y., Kikinis, R., Jolesz, F., and Shenton, M. (1999). Quantitative volumetric MRI study of the cerebellum and vermis in schizophrenia: Clinical and cognitive correlates. *Am J Psychiatry*, (156):1105–1107.
- [2] Nopoulos, P., Ceilley, J., Gailis, E., and Andreasen, N. (1999). An MRI study of cerebellar vermis morphology in patients with schizophrenia: evidence in support of the cognitive dysmetria concept. *Biol Psychiatry*, 46.
- [3] Loeber, R., Cintron, C., and Yurgelun-Todd, D. (2001). Morphometry of individual cerebellar lobules in schizophrenia. *Am J Psychiatry*, 158:952–954.
- [4] Ichimiya, T., Okubo, Y., Suhara, T., and Sudo, Y. (2001). Reduced volume of the cerebellar vermis in neuroleptic-naive schizophrenia. *Biol Psychiatry*, 49:20–27.
- [5] Joyal, C., Pennanen, C., Tiihonen, E., Laakso, M., Tiihonen, J., and Aro-nen, H. (2004). MRI volumetry of the vermis and the cerebellar hemispheres in men with schizophrenia. *Psychiatry Res: Neuro*, 131:115–124.
- [6] Lee, K., Farrow, T., Parks, R., Newton, L., Mir, N., Egleston, P., Brown, W., Wilkinson, I., and Woodruff, P. (2007). Increased cerebellar vermis white-matter volume in men with schizophrenia. *J Psychiatr Res*, 4(8):645–651.
- [7] Okugawa, G., Sedvall, G., Nordström, M., Andreasen, N., Pierson, R., Magnotta, V., and Agartz, I. (2002). Selective reduction of the posterior superior vermis in men with chronic schizophrenia. *Schizophr Res*, 55.
- [8] Okugawa, G., Sedvall, G., and Agartz, I. (2003). Smaller cerebellar vermis but not hemisphere volumes in patients with chronic schizophrenia. *Am J*

- Psychiatry*, 160(9):1614–1617.
- [9] Lingärde, B., Jonsson, S., Luts, A., and Brun, A. (2000). Cerebellar abnormalities in mental illness. a study on purkinje cell density in schizophrenic men. *Eur Child Adolesc Psychiatry*, 9:21–25.
 - [10] Sullivan, E., Deshmukh, A., Desmond, J., Mathalon, D., Rosenbloom, M., Lim, K., and Pfefferbaum, A. (2000). Contribution of alcohol abuse to cerebellar volume deficits in men with schizophrenia. *Arch Gen Psychiatry*, 57:894–902.
 - [11] Supprian, T., Ulmar, G., Bauer, M., Schöler, M., Pöschel, K., Retz-Junginger, P., Schmitt, H., and Heinsen, H. (2000). Cerebellar vermis area in schizophrenic patients – a post-mortem study. *Schizophr Res*, 42:19–28.
 - [12] Kaas, J. (2000). Why is brain size so important: Design problems and solutions as neocortex gets bigger or smaller. *Brain and Mind*, 1:7–23.
 - [13] Harrison, K., Hof, P., and Wang, S. (2002). Scaling laws in the mammalian neocortex: Does form provide clues to function? *J Neurocytol*, 31:289–298.
 - [14] Lüders, E., Steinmetz, H., and Jäncke, L. (2002). Brain size and grey matter volume in the healthy human brain. *Neuroreport*, 13(17):2371–2374.
 - [15] Changizi, M. (2001). Principles underlying mammalian neocortical scaling. *Biol Cybern*, 84(3):207–15.
 - [16] Changizi, M. and Shimojo, S. (2005). Parcellation and area-area connectivity as a function of neocortex size. *Brain Behav Evol*, 66:88–98.
 - [17] Van Essen, D. (1997). A tension-based theory of morphogenesis and compact wiring in the central nervous system. *Nature*, 385:313–318.
 - [18] Cherniak, C., Mokhtarzada, Z., Rodriguez-Esteban, R., and Changizi, K. (2004). Global optimization of cerebral cortex layout. *PNAS*, 101(4):1081–1086.
 - [19] Schmahmann, J., Doyon, J., McDonald, D., Holmes, C., Lavoie, K., Hur-

- witz, A., Kabani, N., Toga, A., Evans, A., and Petrides, M. (1999). Three-dimensional MRI atlas of the human cerebellum in proportional stereotaxic space. *NeuroImage*, 10(3 Pt 1):233–260.
- [20] Sultan, F. and Glickstein, M. (2007). The cerebellum: Comparative and animal studies. *Cerebellum*, 6(3):168–176.
- [21] Hall, H., McNeil, T., Arnborg, S., Agartz, I., Ösby, U., Linder, J., and Sedvall, G. (2000). HUBIN - Human Brain Informatics: A clinical database project for multidisciplinary research in schizophrenia. *Eur Psychiatry*, 15(suppl 2):299s.
- [22] Arnborg, S., Agartz, I., Nordström, M., Hall, H., and Sedvall, G. (2000). Human Brain Informatics - understanding causes of mental illness. *ERCIM News*, 3:24–25.
- [23] Ekholm, B., Ekholm, A., Adolfsson, R., Vares, M., Ösby, U., Sedvall, G., and Jönsson, E. (2005). Evaluation of diagnostic procedures in swedish patients with schizophrenia and related psychoses. *Nord J Psychiatry*, 59(6):457–464.
- [24] Vares, M., Ekholm, A., Sedvall, G., Hall, H., and Jönsson, E. (2006). Characterisation of patients with schizophrenia and related psychosis: evaluation of different diagnostic procedures. *Psychopathology*, 39:286–295.
- [25] Andreasen, N., Cohen, G., Harris, G., Cizadlo, T., Parkkinen, J., Rezai, K., and Swayze II, V. (1992). Image processing for the study of brain structure and function: problems and programs. *J Neuropsychiatry Clin Neurosci*, 4:125–133.
- [26] Andreasen, N., Cizadlo, T., Harris, G., Swayze II, V., O’Leary, D., Cohen, G., Ehrhardt, J., and Yuh, W. (1993). Voxel processing techniques for the antemortem study of neuroanatomy and neuropathology using magnetic resonance imaging. *J Neuropsychiatry Clin Neurosci*, 5:121–130.

- [27] Harris, G., Andreasen, N., Cizadlo, T., Bailey, J., It, H. B., Magnotta, V., and Arndt, S. (1999). Improving tissue segmentation in magnetic resonance imaging: A multispectral supervised discriminant analysis method with automated training class selection.
- [28] Benjamini, Y. and Hochberg, Y. (1995). Controlling the false discovery rate: A practical and powerful approach to multiple testing. *J Royal Stat Soc B*, 57(1):289–300.
- [29] Benjamini, Y. and Yekutieli, D. (2001). The control of the false discovery rate in multiple testing under dependency. *Ann Statist*, 29(4):1165–1188.
- [30] R Development Core Team (2004). *R: A language and environment for statistical computing*. R Foundation for Statistical Computing, Vienna, Austria. ISBN 3-900051-00-3.
- [31] Glickstein, M. (2006). Thinking about the cerebellum. *Brain*, 129(Pt 2):288–290.
- [32] Glickstein, M. (2007). What does the cerebellum really do? *Curr Biol*, 17(19).
- [33] Schmahmann, J. D. (1998). Dysmetria of thought: clinical consequences of cerebellar dysfunction on cognition and affect. *Trends Cogn Sci*, 2(9).
- [34] Fulbright, R., Jenner, A., Mencl, W., Pugh, K., Shaywitz, B., Shaywitz, S., Frost, S., Skudlarski, P., Constable, R., Lacadie, C., Marchione, K., and Gore, J. (1999). The cerebellum’s role in reading: A functional mr imaging study. *AJNR*, 20:1925–1930.
- [35] MacLulich, A., Edmond, C., Ferguson, K., Wardlaw, J., Starr, J., Seckl, J., and Deary, I. (2004). Size of the neocerebellar vermis is associated with cognition in healthy elderly men. *Brain Cog*, 56:344–348.
- [36] Lawyer, G., Nyman, H., Agartz, I., Arnborg, S., Jönsson, E., Sedvall, G., and Hall, H. (2006). Morphological correlates to cognitive dysfunction in

- schizophrenia as studied with bayesian regression. *BMC Psychiatry*, 6:31.
- [37] Andreasen, N., O’Leary, D., Cizadlo, T., Arndt, S., Rezai, K., Ponto, L., Watkins, G., and Hichwa, R. (1996). Schizophrenia and cognitive dysmetria: a positron-emission tomography study of dysfunctional prefrontal-thalamic-cerebellar circuitry. *PNAS*, 93(18):9985–9990.
- [38] Ho, B., Mola, C., and Andreasen, N. (2004). Cerebellar dysfunction in neuroleptic naive schizophrenia patients: clinical, cognitive, and neuroanatomic correlates of cerebellar neurologic signs. *Biol Psychiatry*, 55(12):1146–1153.
- [39] Bernstein, H., Krell, D., Braunewell, K., Baumann, B., Gundelfinger, E., Diekmann, S., Danos, P., and Bogerts, B. (2001). Increased number of nitric oxide synthase immunoreactive purkinje cells and dentate nucleus neurons in schizophrenia. *J Neurocytol*, 30:661–670.
- [40] Tamagaki, C., Sedvall, G., Jönsson, E., Okugawa, G., Hall, H., Pauli, S., and Agartz, I. (2005). Altered white matter/gray matter proportions in the striatum of patients with schizophrenia: A volumetric MRI study. *Am J Psychiatry*, 162(12):2315–2321.
- [41] Mitelman, S., Buchsbaum, M., Brickman, A., and Shihabuddin, L. (2005a). Cortical intercorrelations of frontal area volumes in schizophrenia. *Neuroimage*, 27:753–770.
- [42] Mitelman, S., Shihabuddin, L., Brickman, A., and Buchsbaum, M. (2005b). Cortical intercorrelations of temporal area volumes in schizophrenia. *Schizophr Res*, 76:207–229.
- [43] Jerison, H. (1973). *Evolution of the brain and intelligence*. Academic Press, New York, USA.
- [44] Selemon, L. and Goldman-Rakic, P. (1999). The reduced neuropil hypothesis: A circuit based model of schizophrenia. *Biol Psychiatry*, 45:17–25.

- [45] Varnäs, K., Okugawa, G., Hammarberg, A., Nesvåg, R., Rimol, L., Franck, J., and Agartz, I. (2007). Cerebellar volumes in men with schizophrenia and alcohol dependence. *Psychiatry Clin Neurosci*, 61(3):326–329.
- [46] Miller, A., Alston, R., and Corsellis, J. (1980). Variation with age in the volumes of grey and white matter in the cerebral hemispheres of man: measurements with an image analyser. *Neuropathol Appl Neurobiol*, 6:119–132.
- [47] Harris, G., Schlaepfer, T., Peng, L., Lee, S., Federman, E., and Pearlson, G. (1994). Magnetic resonance imaging evaluation of the effects of ageing on grey-white ratio in the human brain. *Neuropathol Appl Neurobiol*, 20:290–293.
- [48] Tran, K., Smutzer, G., Doty, R., and Arnold, S. (1998). Reduced purkinje cell size in the cerebellar vermis of elderly patients with schizophrenia. *Am J Psychiatry*, 155(9):1288–1290.

Fig. 1. Outlines of the anterior superior, posterior superior, and posterior inferior vermis can be seen in the above mid-sagittal image.

Table 1

Correlations between age and tissue volumes and tissue volume ratios in healthy controls and patients with schizophrenia.

measure	Controls		Patients	
	coef	p val	coef	p val
AS total	-0.43	0.001	-0.01	0.92
PS total	-0.54	<0.001	-0.21	0.13
PI total	-0.26	0.05	-0.08	0.59
AS grey	-0.37	0.005	0.00	1.0
AS white	-0.52	<0.001	-0.07	0.64
PS grey	-0.52	<0.001	-0.21	0.13
PS white	-0.55	<0.001	-0.13	0.36
PI grey	-0.21	0.13	-0.08	0.58
PI white	-0.34	0.01	-0.04	0.77
AS g/w	0.42	0.001	0.07	0.62
PS g/w	0.26	0.05	0.00	0.99
PI g/w	0.30	0.03	-0.05	0.73

Abbreviations: AS = Anterior Superior; PS = Posterior Superior; PI = Posterior Inferior; g/w = grey to white matter ratio.

Table 2

Significance of correlation between white and grey matter volumes of the cerebellar vermis in controls. Results deemed non-significant at a False Discovery Rate of 0.05 are shown as 'n.s.'

	AS white	PS grey	PS white	PI grey	PI white
AS grey	< 0.0001	< 0.0001	0.0002	0.0001	0.0090
AS white		< 0.0001	< 0.0001	n.s.	0.0025
PS grey			< 0.0001	< 0.0001	0.0001
PS white				n.s.	< 0.0001
PI grey					0.0002

Abbreviations: AS = Anterior Superior; PS = Posterior Superior; PI = Posterior Inferior.

Table 3

Significance of correlation between white and grey matter volumes of the cerebellar vermis in patients. Results deemed non-significant at a False Discovery Rate of 0.05 are shown as 'n.s.'

	AS white	PS grey	PS white	PI grey	PI white
AS grey	< 0.0001	n.s.	n.s.	0.0014	0.0005
AS white		n.s.	< 0.0001	n.s.	< 0.0001
PS grey			< 0.0001	n.s.	n.s.
PS white				n.s.	0.0041
PI grey					< 0.0001

Abbreviations: AS = Anterior Superior; PS = Posterior Superior; PI = Posterior Inferior.

Table 4

Fisher's Z scores for a difference in correlation coefficient between patients and controls. A [†] indicates significant difference.

	AS white	PS grey	PS white	PI grey	PI white
AS grey	n.s.	0.002	n.s.	n.s.	n.s.
AS white		0.006	n.s.	n.s.	n.s.
PS grey			n.s.	n.s.	0.003
PS white				n.s.	n.s.
PI grey					n.s.

Abbreviations: AS = Anterior Superior; PS = Posterior Superior; PI = Posterior Inferior.

Table 5

The mean and standard deviation of grey/white matter tissue volume ratios for controls and patients, and significance levels for a difference in mean (t) and variance (F) between these measures. FDR suggests an alpha of 0.01 will result in less than 5% false positives.

AS	6.43 (1.32)	7.83 (1.77)	<0.001	0.03
PS	7.43 (1.19)	8.64 (1.71)	<0.001	0.009
PI	7.82 (1.83)	8.56 (2.56)	0.09	0.02
AS/PS	11.67 (2.37)	17.06 (4.74)	<0.001	<0.001
AS/PI	13.34 (3.39)	14.94 (4.85)	0.05	0.01
PS/AS	4.14 (0.88)	4.11 (1.27)	0.89	0.008
PS/PI	8.52 (1.92)	7.86 (3.01)	0.18	0.001
PI/AS	3.87 (1.11)	4.61 (1.43)	0.004	0.07
PI/PS	6.94 (1.66)	9.86 (2.69)	<0.001	<0.001

Abbreviations: AS = Anterior Superior; PS = Posterior Superior; PI = Posterior Inferior.

Table 6

The mean and standard deviation of the ratio of each tissue volume to total vermis tissue volume, for controls and patients, and significance levels for a difference in mean (t) and variance (F) between these measures. FDR suggests an alpha of 0.01 will result in less than 5% false positives.

Struct	Controls	Patients	t	F
AS grey	0.39 (0.02)	0.42 (0.03)	<0.001	0.03
AS white	0.06 (0.01)	0.06 (0.01)	0.009	0.75
PS grey	0.25 (0.02)	0.22 (0.03)	<0.001	0.006
PS white	0.03 (0.01)	0.03 (0.01)	<0.001	0.45
PI grey	0.23 (0.03)	0.24 (0.03)	0.008	0.6
PI white	0.03 (0.01)	0.03 (0.01)	0.98	0.17

Abbreviations: AS = Anterior Superior; PS = Posterior Superior; PI = Posterior Inferior.

Table 7

Results from the MRI based studies of the vermis cited in this manuscript.

Source		#patients/controls	Results
Levitt et al. 1999	(1)	15/15	total white volume inc.
Nopoulos et al. 1999	(2)	65/65	Cross section of AS red.
Loeber et al. 2001	(3)	19/19	total vermis volume red.
Ichimiya et al. 2001	(4)	20/20	total vermis volume red.
Joyal et al. 2004	(5)	38/26	total vermis volume red., AS* and PS area on mid-sagittal slice red.
Lee et al. 2007	(6)	40/40	total white volume inc.
Okugawa et al. 2003	(8) [†]	59/57	Total, AS, PS, and PI volumes red.
Sullivan et al. 2000	(10)	46/61	Volume red.*

*Only when co-morbid for alcohol.

[†](7; 36; 45) contained subsets of the subjects studied in (8), and are not included in the table.

Abbreviations: inc. = increased; red. = reduced; AS = Anterior Superior; PS = Posterior Superior; PI = Posterior Inferior.

Figure

[Click here to download high resolution image](#)



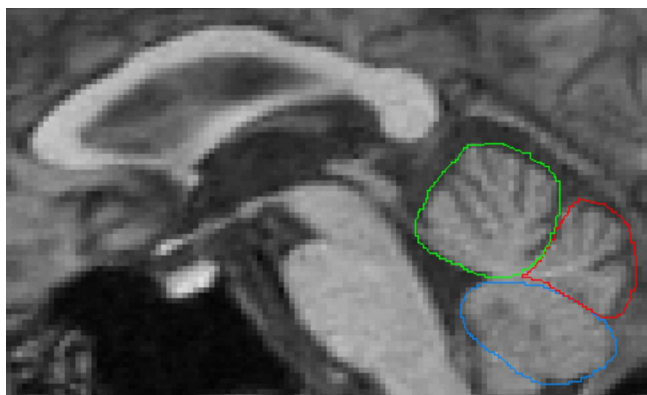

foo